#### **Case Brief**

A 28-year-old nondiabetic, nonhypertensive housewife ,presented to the Skin Opd with asymptomatic rashes over her body increasing since last 2 months.

On examination- general survey-pallor present, Inguinal & epitrochlear lymphnodes- enlarged and rubbery rest unremarkable

Systemic examination-unremarkable

Cutaneous examination- annular plaques present over her face and extremities. Palms & sole- multiple discrete hyperpigmented macules, tender on deep palpation Mucosa- split papules present over angle of mouth Flat topped moist papules present over perianal and vuval region.

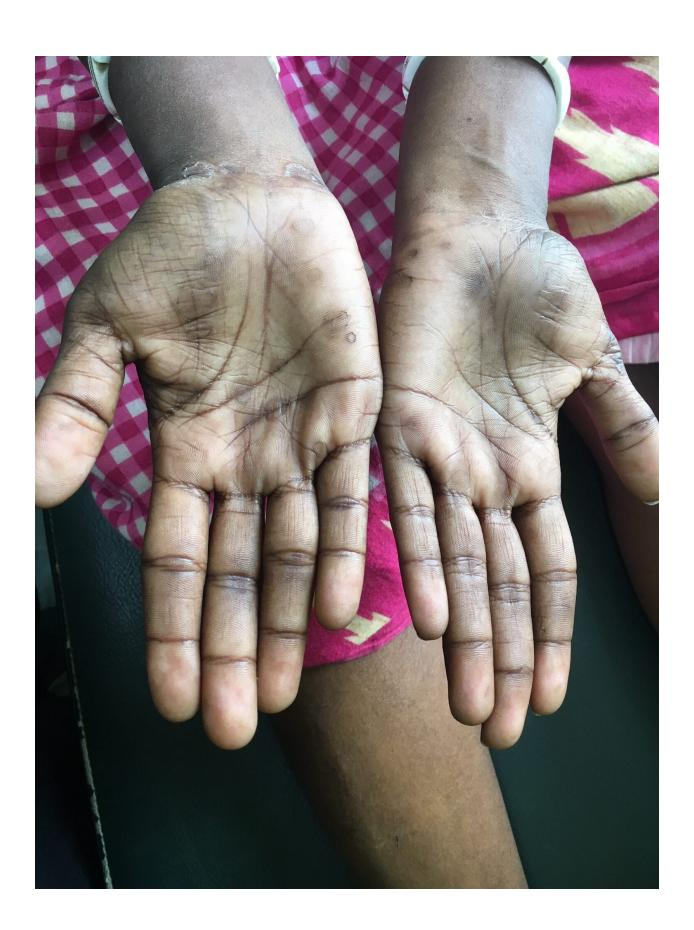



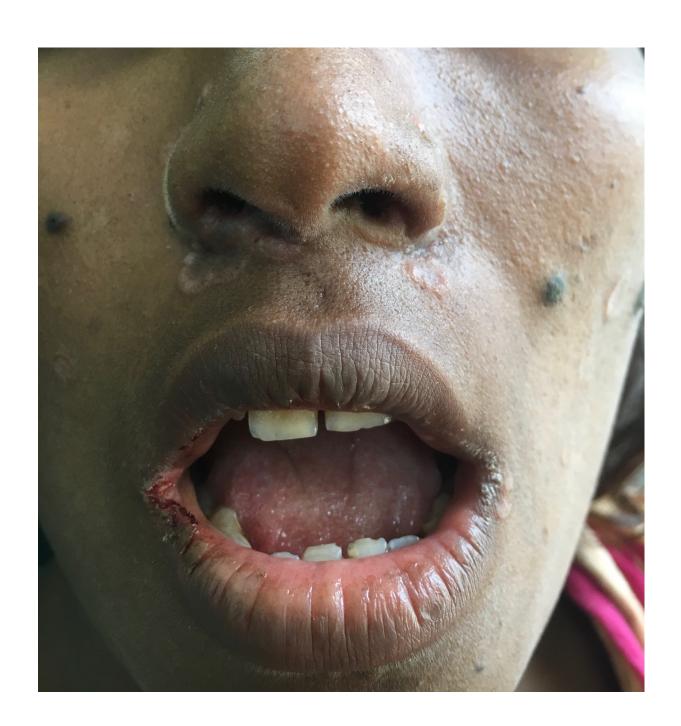

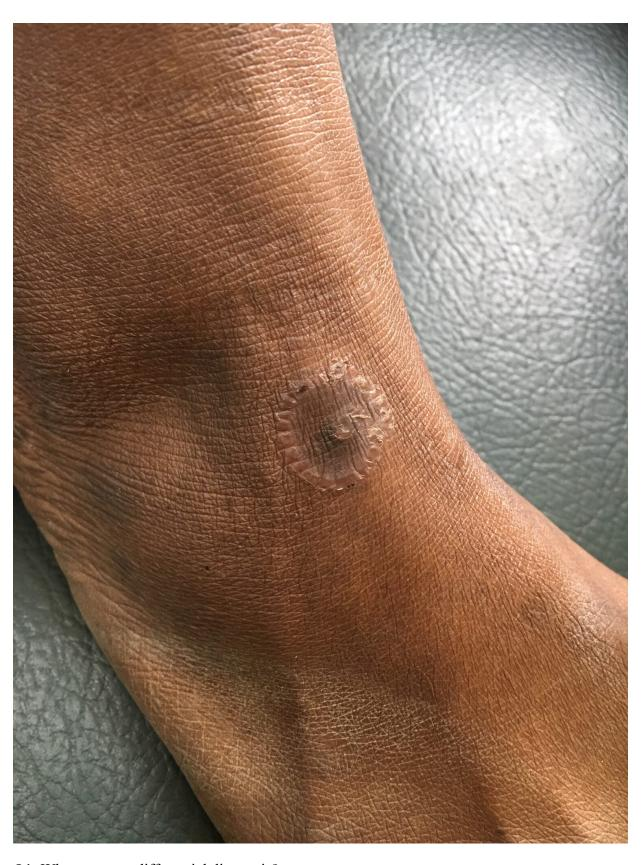

Q1. What are your differential diagnosis?

- Q2. What is your provisional diagnosis?
- Q3. What is the most important History that needs to be taken?
- Q4. What is your next line of management?
- Q5. What is the treatment of choice of this condition?

#### Case Credit

Dr Ismat Ara Khan Resident, Dermatology Medical College Kolkata

# **ANSWERS**

### Q1. D/D of this particular case will differ as per the different morphologies of the lesions-

**Annular plaque-** Granuloma annulare Tinea corporis

Annular lichen planus

## **Condylomata Lata**

Condyloma accuminata

Oral mucosa- (split papules)

Angular cheilitis

Tongue- geographic tongue

## Q2. Secondary syphilis

### **Q3. SEXUAL HISTORY**

- o Sexually active or not
- Last exposure
- Number of partners
- Unprotected sex or not
- Mode of sex
- Sexual preference

### Q4. VDRL with titre

Q5. Benzathine penicillin G 2.4 mega units IM single dose divided into each buttocks ( APST)